IJPSR (2011), Vol. 2, Issue 11



INTERNATIONAL JOURNAL OF PHARMACEUTICAL SCIENCES AND RESEARCH



Received on 30 June, 2011; received in revised form 16 October, 2011; accepted 28 October, 2011

HYPOLIPEDEMIC EFFECT OF CYNODON DACTYLON ON HISTOPATHOLOGICAL STUDY AND DNA FRAGMENTATION ANALYSIS IN EXPERIMENTALLY INDUCED HYPERCHOLESTEREMIC RATS

C. Selva Kumar * and R. Kalaivani

Department of biochemistry, Sri Manakula Vinayagar Medical College & Hospital, Madagadipet, Puducherry-605107, India

ABSTRACT

Keywords: Cynodon dactylon, Cholesterol, DNA fragmentation

Correspondence to Author:

Dr. C. Selva Kumar

Assistant professor, Department of Biochemistry, Sri Manakula Vinayagar Medical College and Hospital, Madagadipet, Puducherry-605107, India Hypercholesteremia is one of the risk factors for coronary artery disease. The present study highlights the efficacy of Ayurvedic herbal formulation Cynodon dactylon (Bermuda grass) on histopathological study and DNA fragmentation analysis in experimentally induced hypercholesteremic rats. Four groups of rats were employed namely control, hypercholesterolemia rats (4% Cholesterol+1% cholic acid), Cynodon dactylon treatment in hypercholesteremic rats and Cynodon dactylon alone treated rats. Results of DNA fragmentation was found to be greater in High cholesterol diet fed groups. Lesser fragmentation was found in high cholesterol diet + Cynodon dactylon treated group when compared to the high cholesterol diet group. Cynodon dactylon alone treated group is comparably similar to that of normal group (lesser fragmentation). Histopathological study of thoracic aorta of Cynodon dactylon treated group shows decrease in atherogenicity compared to untreated high cholesterol diet fed rats. The data demonstrated that Cynodon dactylon formulation was associated with hypolipidemic effects on the experimentally induced hypercholesteremic rats.

INTRODUCTION: Coronary heart disease resulting from progressive atherosclerosis remains the most common cause of morbidity and mortality all over the world¹. In developing countries, the incidence of cardiovascular disease is increasing alarmingly. India is on the verge of cardiovascular epidemics^{2, 3}. The circulatory system disorders are going to be the greatest killer in India by the end of the year 2015⁴.

Hyperlipidemia (mainly increased level of cholesterol or low density lipoprotein (LDL)-cholesterol) is an important risk factor in the initiation and progression of atherosclerotic lesions ^{5, 6}. The beneficial effect of lowering elevated serum cholesterol level in the prevention of coronary heart disease is well established ^{7, 8}. Generally the therapeutic purpose of using hypolipidemic drugs is to reduce the elevated levels of plasma lipids, notably cholesterol established ⁹. Some of the major limitations in the effective pharmacological treatment of hyperlipidemia are the constraints imposed on healthcare resources, particularly in the low-and middle income countries ¹⁰. There is a need to tackle this physiological problem as it is attaining grave proportions globally. In this scenario, the problem may be tackled by the use of natural agents due to their cost effectiveness and minimal side-effects ¹¹. In recent times, much research interest has been focused on various herbs that possess hypolipidemic properties that may be useful in reducing the risk of cardiovascular diseases ¹².

Cynodon dactylon Pers. (CD), (Family: Graminae, Dhub in Hindi, Bermuda grass in English) is a creeping grass found in warm climates all over the world between 45° south and north attitude ¹³. The juice of the plant is astringent and is applied externally to fresh cuts and wounds ¹⁴. It is also used in treatment of catarrhal opthalmia, dropsy, hysteria, epilepsy, insanity, chronic diarrhea and dysentery ¹⁵.

The plant is folk remedy for calculus, cancer, carbuncles, cough, hypertension, snakebites, stones, gout and rheumatic affections ¹⁶. Ethanol extract of aerial parts of *C. dactylon* has also marked CNS depressant ¹⁷ and antioxidant activities ¹⁸. Roots and rhizomes of this plant are used in different diseases like chronic diarrhea, inflammation, skin rashes and excess bleeding. It has also antiestrogenic, antimicrobial, anathematic, antihistaminic, antiemetic, antipyretic, antidiabetic and antioxidant activities ^{19, 20}.

In some provinces of Iran (such as Azerbaijan and Kurdistan), *Cynodon dactylon* which is locally named as Chayer, has been traditionally used for cardiovascular diseases. Many people of these regions believe that the extract of the rhizome has curative effects in coronary artery diseases and in heart failure ²¹. In addition, uncontrolled studies by some Iranian cardiologists have shown cardio protective effects in the patients who used the plant traditionally.

Hence, the present study was undertaken to evaluate the hypolipidemic effect of *Cynodon dactylon* in experimentally induced hypercholesteremic rats.

MATERIALS AND METHODS:

Drug and dosage: The plant material was collected at Chennai, Tamil Nadu and was authenticated by, Captain Srinivasa Murthi Drug Research Institute for Ayurveda, Arumbakkam, and Chennai. The whole plant up to 500g was extracted with boiling water for 48hrs.

The resulting extract were filtered and concentrated in Rota vapor under reduced pressure. The concentrated extract was lyophilized to get a powder (yield 15.8%w/v) .The lyophilized powder was administered at the dose of 750mg/kg body weight for 45 days.

Animals: Healthy male albino rats (200-250g) of Wistar strain were used for the study with the approval of Institute's animal ethics committee. The animals were purchased from Central Animal House Block, Sri Manakula Vinayagar Medical College & Hospital (SMVMCH). The animals were housed in a large spacious cage, bedded with husk and were given food and water. The animal house was ventilated with a

12hr light/dark cycle, throughout the experimental period. Animal experimentation was conducted according to the current institutional regulations. The animals were maintained on a commercial rat feed manufactured by M/s. Pranav Agro Industries Ltd., India, under the trade name 'Amrut rat feed'. The feed contains 5% fat, 21% protein, 55% nitrogen free extract, 4% fiber (wt/wt) with adequate vitamin and mineral content.

At the end of the experimental period (45 days), the animals were sacrificed by cervical decapitation. The aorta was excised immediately, washed with cold saline. The liver tissues were stored at -20°c. A 10% homogenate of liver tissue was prepared using 0.01M Tris HCl buffer pH 7.4. The aorta was fixed by 10% formalin for histopathological studies.

Experimental design: The animals were divided into four groups of six rats as follows;

Groups	Treatments
Group I	Control rats fed with normal diet for 45 days
Group II	Rats fed with hypercholesteremic diet (HCD) for 45 days
	Rats fed with hypercholesteremic diet (HCD) for 45 days
Group III	+ administrated with CD (750mg/kg body weight) orally
	for last 30 days
	Rats administered with normal diet for 45 days +
Group IV	administrated with CD alone (750mg/kg body weight)
	orally for last 30 days

The high cholesterol diet (HCD) consists of normal rat chow supplemented with 4% cholesterol (w/w) and 1% cholic acid (w/w).

Histological studies: For light microscopic studies, the aorta samples of control and test animals which were fixed in 10% formalin, embedded in paraffin, sectioned at 4μ m thickness and stained with hematoxylin and eosin. Hematoxylin and eosin stain for aorta has been used in this study was according to culling ²².

Electrophoretic detection of DNA fragmentation: The isolation of DNA from liver was done according to the method of Lwasa *et al* 23 .

Spectrophotometric analysis of DNA sample: The concentration and purity of the DNA samples were checked as follows. To 990µl of sterile distilled water, 10µl of DNA samples was added and mixed uniformly. Using appropriate blank as reference, the DNA was

scanned in 1 cm path length quartz cuvette at 260nm and 280nm in a double beam model shimadzu, UV-VIS spectrophotometer.

Purity assessment formula = OD_{260} / OD_{280}

Thus the concentration of the DNA/RNA was calculated by using the above formula.

DNA/RNA concentration (µg/ml)

= $OD_{260} \times 50$ (or 40) x dilution factor/1

Where, 50 = Standard quantity of dsDNA/ 1(OD₂₆₀) and 40 = Standard quantity of RNA/ 1(OD₂₆₀).

Dilution factor = 100(10µl made up to 1.0 ml)

DNA samples corresponds to 1 μ g of DNA were electrophoresed on 1.0% agarose gel with a constant voltage of 50v for 2 hrs. Gel were stained with ethidium bromide and viewed under UV-transilluminator and photographs were taken using Nikon cool pix 4500, digital camera.

RESULTS:

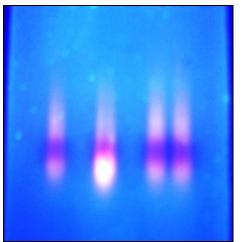

Lane 1: Control Lane 2: HCD Lane 3: HCD + CD Lane 4: CD

FIG. 1: EFFECT OF CYNODON DACTYLON ON THE HYPERCHOLESTROLEMIC INDUCED DNA- FRAGMENTATION IN CONTROL AND EXPERIMENTAL RATS

Fig. 1 shows the agarose gel electrophoretic pattern of DNA fragmentation in control and experimental rats. It was found that that there was a marked increase in the levels of DNA fragmentation in HCD induced rats (lane 2) when compared to control rats. **Fig. 2d** extract treatment restores the HCD induced DNA fragmentation to near control (lane 3). Cynodon

dactylon itself had no change in the level of DNA fragmentation when compared with control rats.

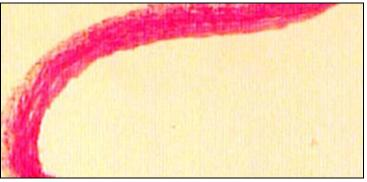

FIG. 2A: HISTOPATHOLOGICAL STUDY OF AORTA OF CONTROL RATS

Fig. 2A showed no pathological changes in rats of control group (100X).

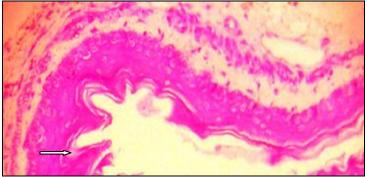

FIG. 2B: HISTOPATHOLOGICAL STUDY OF AORTA OF HYPERCHOLESTEREMIC RATS

Fig. 2B shows rats fed with an atherogenic diet developed typical plaques characterized by vaccine of thickening of the intima, migration of smooth muscle cells to the intima (shown by arrow mark), adhesion and infiltration of macrophages and mononuclear cells to the intima, appearance of foam cells and punctuate and lamellar calcification under the endothelium are seen (100X).

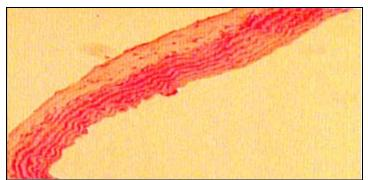

FIG. 2C: HISTOPATHOLOGICAL STUDY OF AORTA OF HYPERCHOLESTEREMIC RATS FED WITH CYNODON DACTYLON

Fig. 2C shows pathological changes of thoracic aorta in HCD + CD groups were less visible than that in atherosclerotic group, but shown less thickening of the intima and foam cells count (100X).

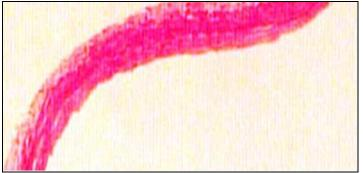

FIG. 2D: HISTOPATHOLOGICAL STUDY OF AORTA OF CYNODON DACTYLON ALONE TREATED RATS

Fig. 2D shows *Cynodon dactylon* alone treated rats showed normal intimal-medial thickening without inflammatory cellular infiltration, and was comparable with that in control group (100X)

DISCUSSION: The present work explores the cellular changes that are featured in early stages of atherosclerosis (hypercholesterolemia), which if unchecked leads to complicated atherosclerotic plaque formation. The hallmark feature of early stage atherosclerosis is the appearance of foam cells ²⁴, which is evident in the photomicrographs of untreated HCD group.

In the histological examination of section of thoracic aorta of rats of each group, myointimal thickening with scant accumulation of basophilic material and foam cells were observed in HCD induced rats, when using hematoxylin and eosin staining. The intimal thickening was greater when compared to the control rats, suggesting the onset of atherosclerosis. However, those fat deposits or foam cells are reduced in *Cynodon dactylon* treated group with an aortic histology that is comparable with that of controls.

Similarly, we can see that groups with *Cynodon dactylon* administration alone showcase a normal aortic morphology like that of controls. Hence a favorable influence of *Cynodon dactylon* on abnormal level of aortic lipid in early phase of atherosclerosis is seen, thus anti-atherogenic effect of *Cynodon dactylon* is obvious from the absence of lipid laden foam cells in treated group.

Oxygen free radicals are reported to be generated during hypercholestrolemic atherogenesis ²⁵. Oxidative modification of lipid, i.e. oxidized low-density lipoprotein (Ox-LDL) has been suggested to play a critical role in the pathogenesis of atherosclerosis ²⁶. LDL oxidation plays an important role in plaque growth and degenerative changes leading to cell disruption and death ²⁷.

Agarose gel electrophoresis of cellular DNA showed ladder pattern (streak) of DNA fragmentation in HCD administered group, this might be due to increased endogenous DNAse activity by ROS which cut the internucleosomal region of liver cell (hepatocytes) into many fragments. This internucleosomal DNA fragmentation will activate caspase, which in turn activates apotosis ²⁸ from many studies it has been proposed that ROS produced by HCD are known to be potent inducers of cardiac apoptosis ²⁹.

DNA fragmentation was found to be greater in HCD fed groups, indicating extensive oxidative damage and DNA strand breaks, DNA fragmentation could be observed as discrete bands. Lesser fragmentation was found in HCD + CD treated group when compared to the HCD alone group. *Cynodon dactylon* alone treated group is comparably similar to that of normal group (lesser fragmentation).

The results of the present study indicate that *Cynodon dactylon* can reduce the oxidative damage caused by oxidized LDL on arterial walls of HCD rats due to its antioxidant property. Endothelial – intimal thickening and DNA fragmentations are increased in HCD group, which have been reversed to normal by treating with *Cynodon dactylon*.

Hence, these data suggest that *Cynodon dactylon* possesses anti- atherogenic properties.

ACKNOWLEDGMENTS: Authors thankful to Sri Manakula Vinayagar Medical College & Hospital, Puducherry, for providing the facilities to carryout the research work

REFERENCES:

 Yusuf S, S. Reddy, S. Ounpuu and S. Anand. Global burden of cardiovascular disease. Part I: General consideration, the epidemiologic transition, risk factor and impact of urbanization. Circulation 2001; 104: 2746-2753.

- Grover A, A. Bahl, R. Vijayvergiya, R.M. Kumar and S.T. Thingan. Changing trends of burden of cardiovascular disease in India. Implication for prevention based on 2001 census. Indian Journal Cardiology 2003; 6: 59-63.
- Okrainec.K, D.K. Banerjee and M.J. Eisenberg 2004.Coronary artery disease in the developing world. Am. Heart J 2004; 148: 7-15.
- 4. Kaul U, R. Sapra and T. Ghose .Coronary Artery Disease in Indians: A Global Perspective 1998; 11-25.
- Goldstein J.L, H.G. Schrott, W.R. Hazard, E.L. Bierman, A.G. Motulsky. Genetic analysis of lipid levels in 176 families and delineation of new inherited disorders, combined hyperlipidemia. Journal of Clinical Investigation1973; 52: 1544-1568.
- Harrison D, K.G. Kathy, B. Hornig, H. Drexler. Role of oxidative stress in atherosclerosis. American Journal of Cardiology 2003; 91: 7-11.
- Lipid Research Clinics Program. The lipid research clinics coronary primary prevention trial results: 1. the relationship of reduction in incidence of coronary heart disease to cholesterol lowering. Journal of American Medical Association 1984; 251: 251-364.
- Simons L.A. Additive effect of plant sterol-ester margarine and cerivastatin in lowering low density lipoprotein cholesterol in primary hypercholesterolemia. American Journal of Cardiology 2002; 90: 737-740.
- 9. Lipid Research Clinics Program. The lipid research clinics coronary primary prevention trial results: 11. The relationship of reduction in incidence of coronary heart disease to cholesterol lowering. Journal of American Medical Association 1984; 251: 365-374.
- Bergman M. B, K. Kranjcevic, Z. Reiner, B.S. Milakovic, S. Stojanovic and S. Pehar. Drug therapy of cardiovascular risk factors: guidelines versus reality in primary health care service. Croat. Med. J 2005; 46: 984-989.
- 11. Oluwatosin A, A. Olajumoke, A. Jonah, and A.F.Michael. Lipidlowering effects of methanolic extract of *Vernonia amygdalina* leaves in rats fed on high cholesterol diet. Vascular Health and Risk Management 2008; 4: 235-241.
- 12. Craig, W. J. Health-promoting properties of common herbs. Am. J. Clin. Nutr7 1999; 0: 491
- 13. Chopra RN, Nayer SL, Chopra IC. Glossary of Indian Medicinal Plants. CSIR, New Delhi: Publication and Information Directorate, 1999: 88.
- 14. Kirtikar KR, Basu BD. Indian Medicinal Plants ,Sri Sat guru Publications Delhi, 3rd Ed,Vol VIII, 2001:3692.
- 15. Nadkarni AK. *Indian Meteria Medica*, Popular Prakashan, Mumbai, 3rd Ed, Vol I, 2000: 425.

- 16. Vaidyaratnam PSV. Arya Vaidya Sala, Kottakkal, Orient Longham, Chennai, Vol II, 2003: 289.
- Pal DK. Evaluation of CNS activities of aerial parts of *Cynodon dactylon* Pers in mice. Acta Pol Pharm-Drug Res 2008; 65: 37-43.
- Pal DK, Kumar M, Chakrabarty P, Kumar S. Evaluation of the antioxidant activity of aerial parts of *Cynodon dactylon*. Asian J Chem. 2008; 20: 2479-2481.
- 19. Pal DK, Dutta S. Evaluation of antioxidant activity of the roots and rhizomes of *Cyperus rotundus* L.Indian J Pharm Sci .2006; 68: 256-258.
- Weenam H, Nkunya MH, Bray DH, Mwabumbi L, Kinabo LS, Kilimali VA, Winjnberg TB. Antimalarial compounds containing an alpha, beta unsaturated carbonyl moiety from Tanzanian medicinal plants. Planta Med 1990; 56: 371-373.
- 21. Miraldi E, Ferri S, Mostaghimi V. Botanical drugs and preparations in the traditional medicine of West Azerbaijan (Iran). J Ethnopharmacol. 2001; 75: 77–87.
- 22. Culling C. F. A, Reid, P. E, Clay, M. G., and Dunn, W. L. The histochemical demonstration of O-acylated sialic acid in gastrointestinal mucins; their association with the potassium hydroxide-periodic acid-Schiff effect. Histochem Cytochem.1974; 22: 826-31.
- Iwasa M, Y. Maeno, H. Inoue, H. Koyama & R. Matoba: Induction of apoptotic cell death in rat thymus and spleen after a bolus injection of methamphetamine. Int. J. Leg. Med 1996; 109: 23–28.
- 24. .Deepa P. R, Varalakshmi, P., Atheroprotective effect of endogeneous heparin derived treatment on the aortic disturbances and lipoprotein oxidation in hypercholestrolemic diet fed rats 2005; 355:119-30.
- Prasad K, Kalra. J, Oxygen free and hypercholesterolemia. Atheroscleosis: effect of vitamin E. Am Heart Journal 1993; 1259:58-773.
- Kyonko Nishi, Masaaki Uno, Kenj Fukuzawa., Hidehisa Horiguchi, Kiyohito Shinno ,Shinji nagahiro.Clinico pathological significance of lipid peroxidation in carotid plaques. Atherosclerosis 2002; 160: 289-296
- 27. Stefan Jovinge, Milta Crisby., Johan Thyberg., Jan Nilsson., DNA fragmentation and ultra structural changes of degenerating cells in atherosclerotic lesions in smooth muscle cells exposed to oxidized LDL *in vitro*. Atherosclerosis, Thrombosis and vascular biology 1997; 17: 2225-2231.
- 28. Saraste A, Pulki K.: Morphologic and biochemical hall- marks of apoptosis. Cardiovascular Res 2000; 45:528-537.
- 29. Gottlieb R.A, Engler R.L. Apoptosis in myocardial ischemiareperfusion. Ann. N.Y. Acad. Sci. 1999; 874:412–426.
